

Treatment of clinically diagnosed oral pemphigus



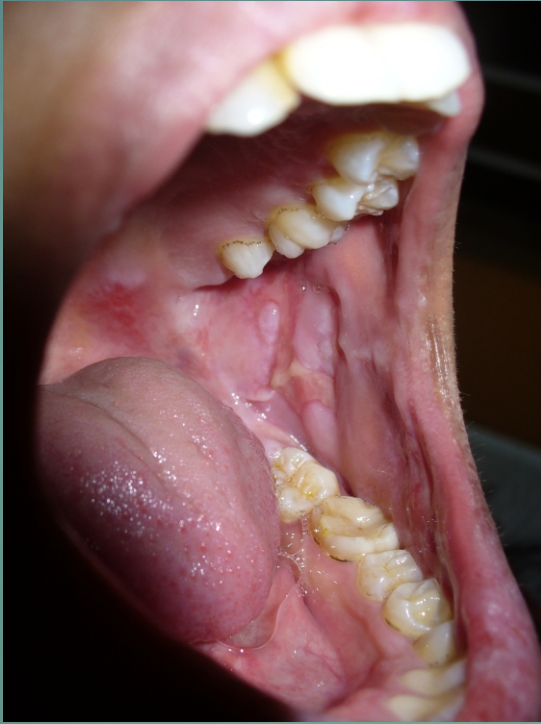

At presentation



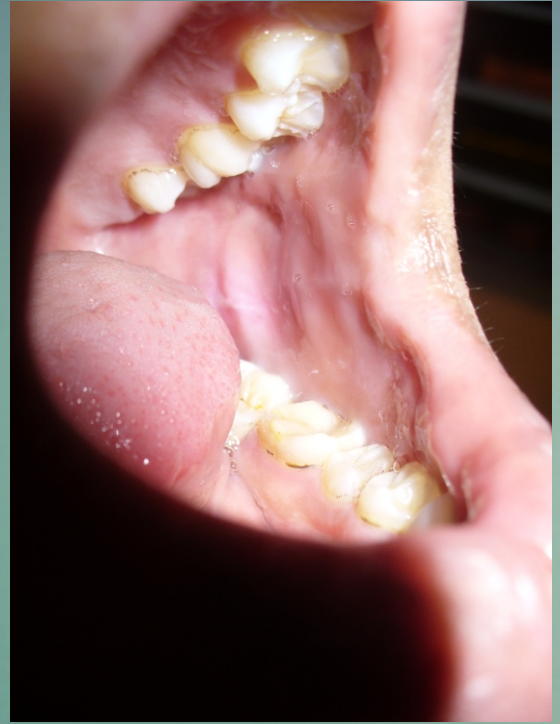

One week follow up



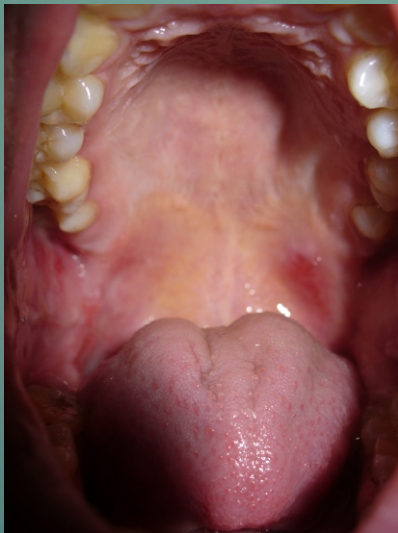

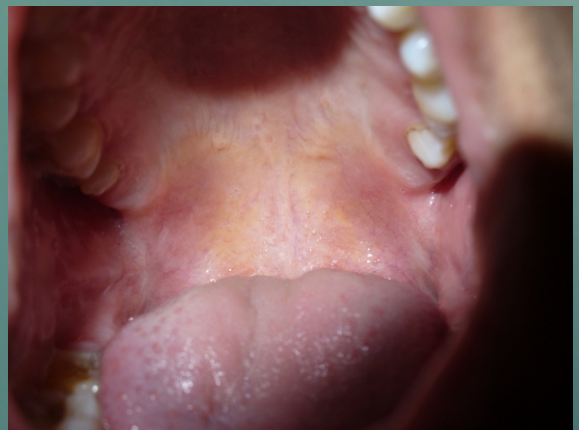

Recurrences were very mild and were treated uneventfully .